Arm Bones



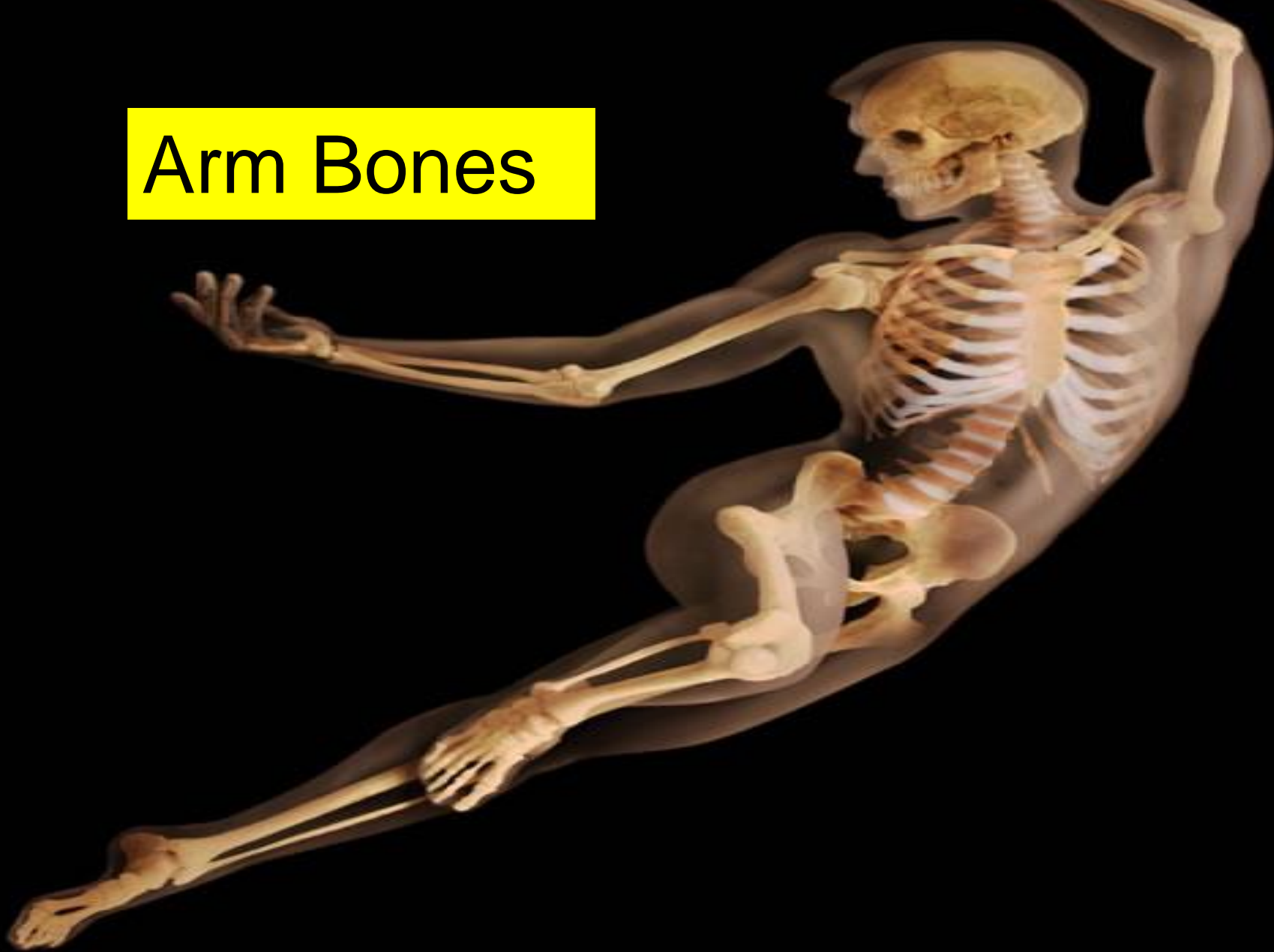

- **Scapula**
- Spine
- Acromion
- Coracoid process
- Glenoid cavity
- Suprascapular notch
- Acromioclavicular joint

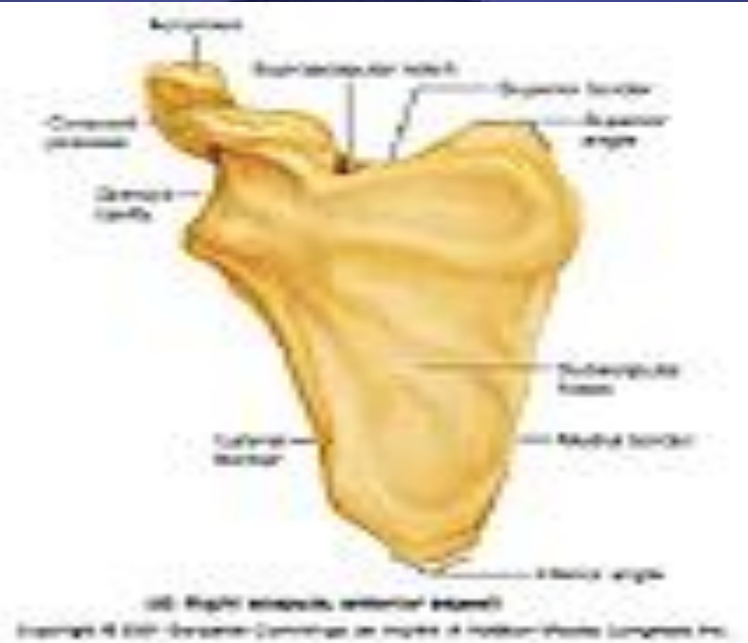

Clavicle



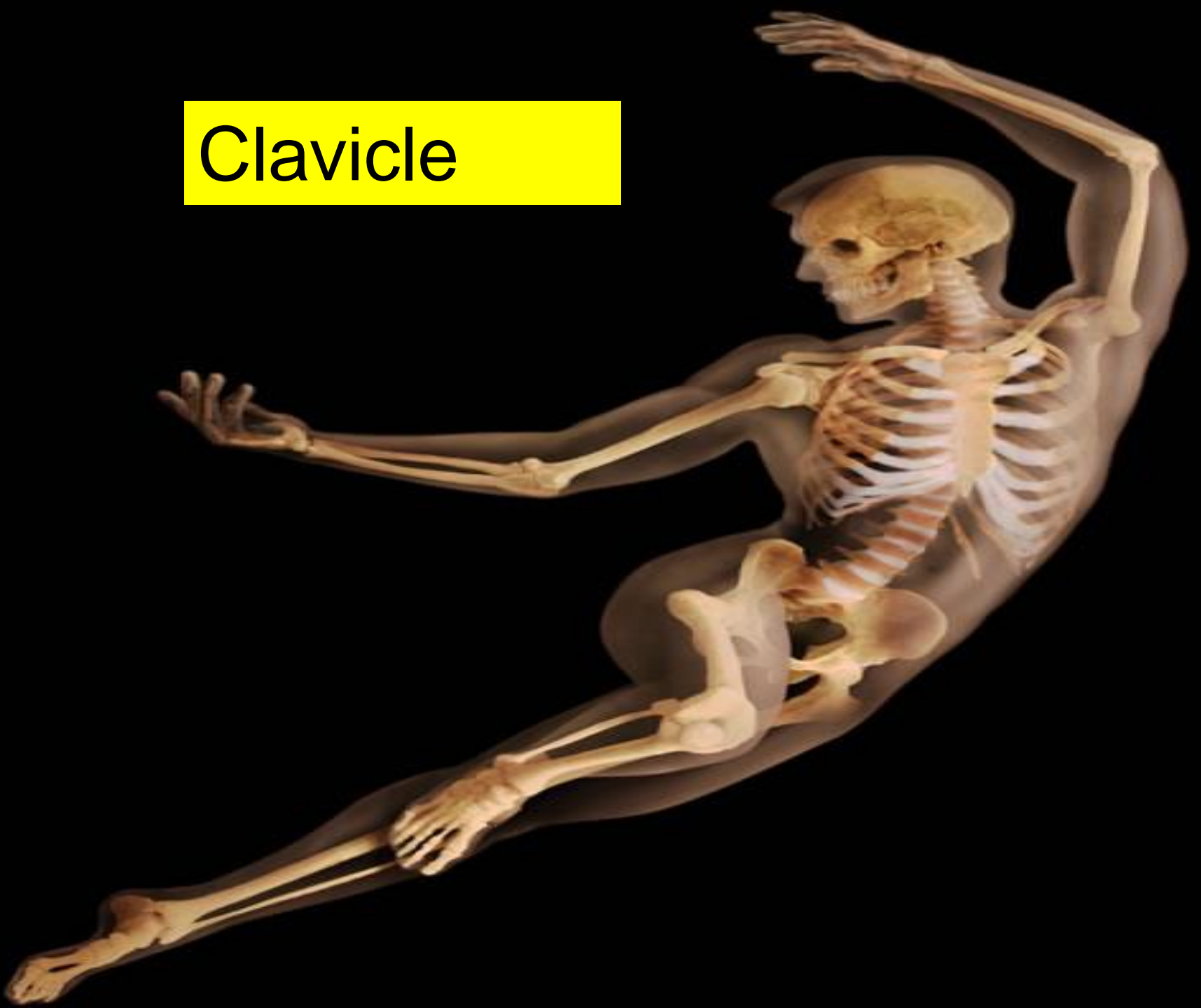

Ulna

- Olecranon process
- Styloid process of ulna



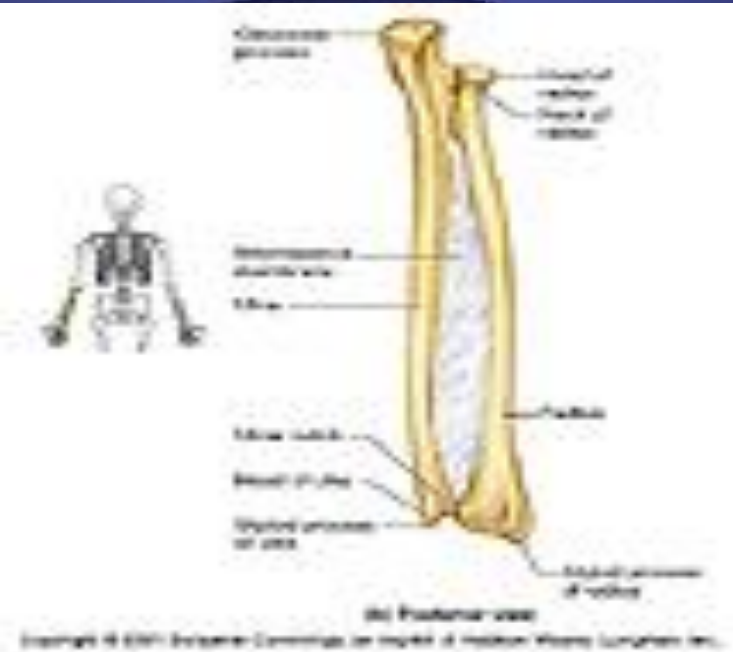

Radius

- radial tuberosity



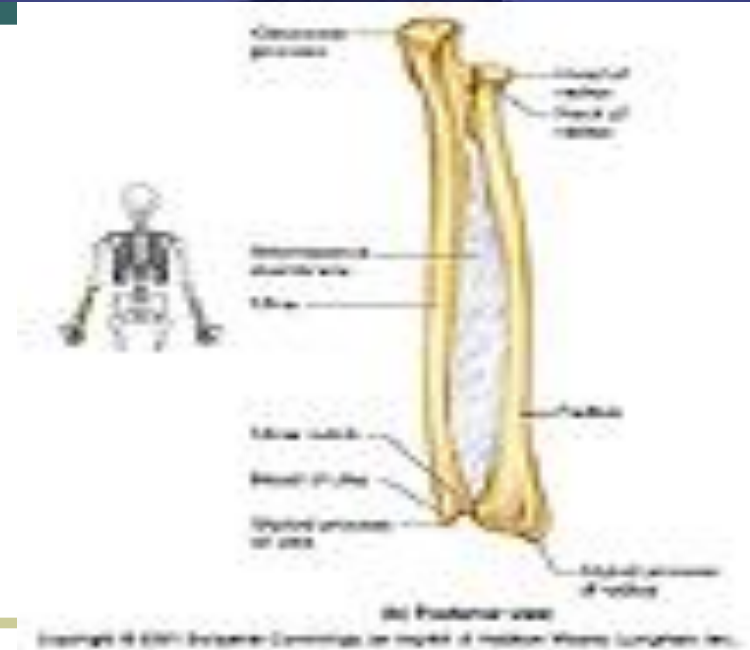

- Scaphoid
- Carpals
- Metacarpals
- phalanges



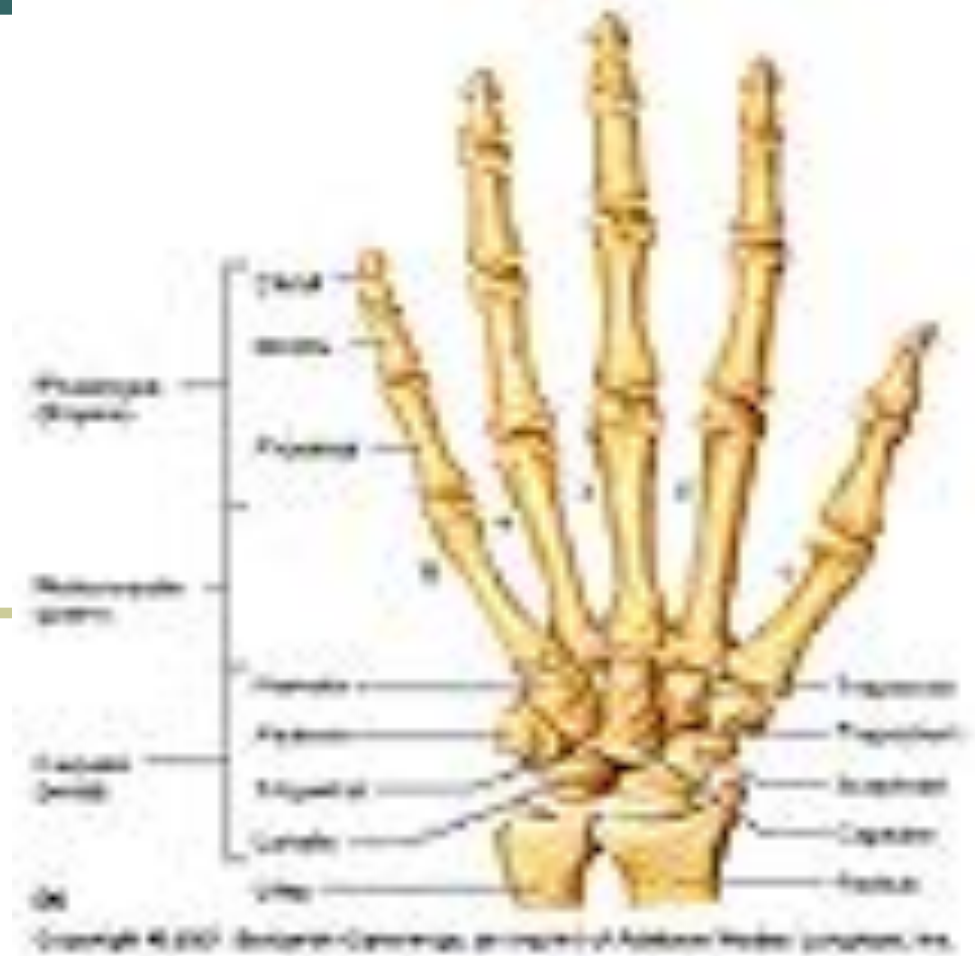

Spelling
counts

