



# **Body Bones**

**Skull**

**Auditory Ossicles**

**Hyoid bone**

# Vertebrae

- ❖ Cervical
- ❖ Thoracic
- ❖ Lumbar
- ❖ Sacrum
- ❖ Coccyx

- 26 total vertebrae (24+2)



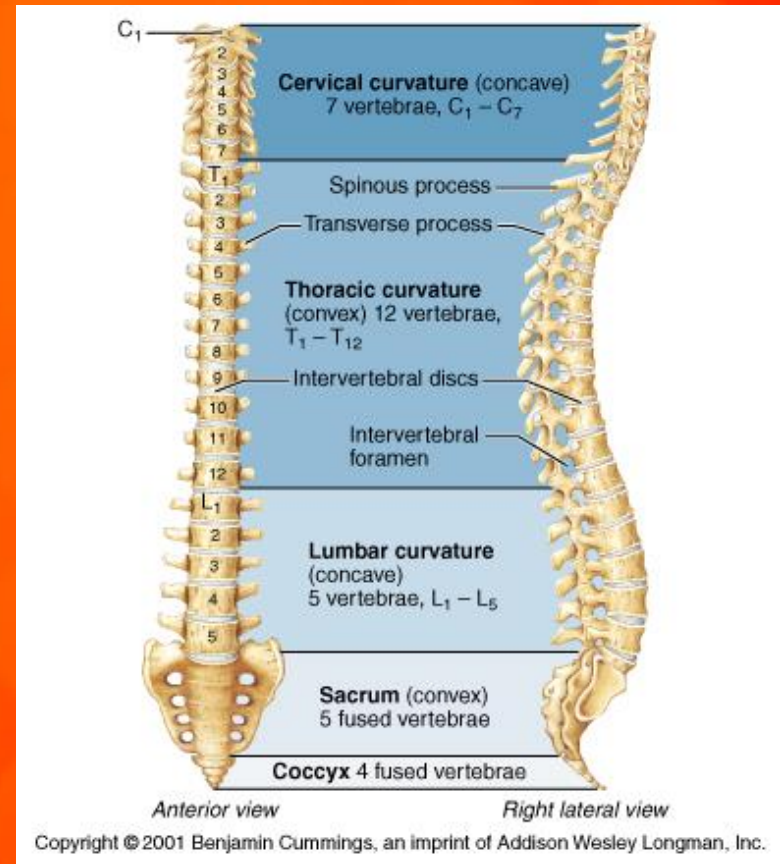

# Vertebrae (cont)

- Spinous process
- Transverse Process
- Atlas
- Axis



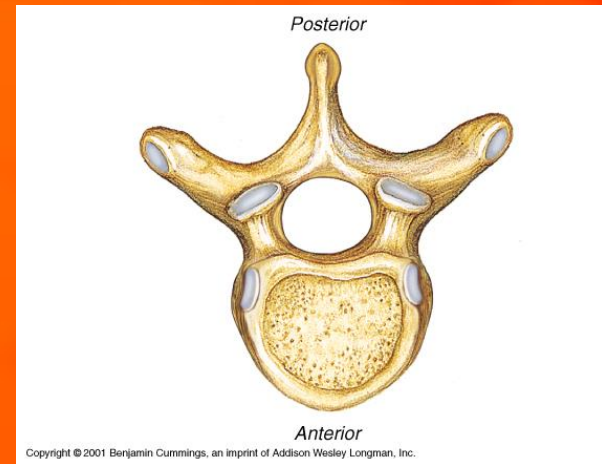

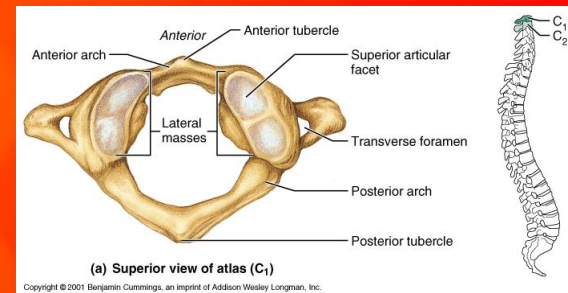

# Ribs

- True ribs (7)
- False Ribs (5)  
12 ribs total
  - (floating ribs – bottom 2)
- Costal cartilage

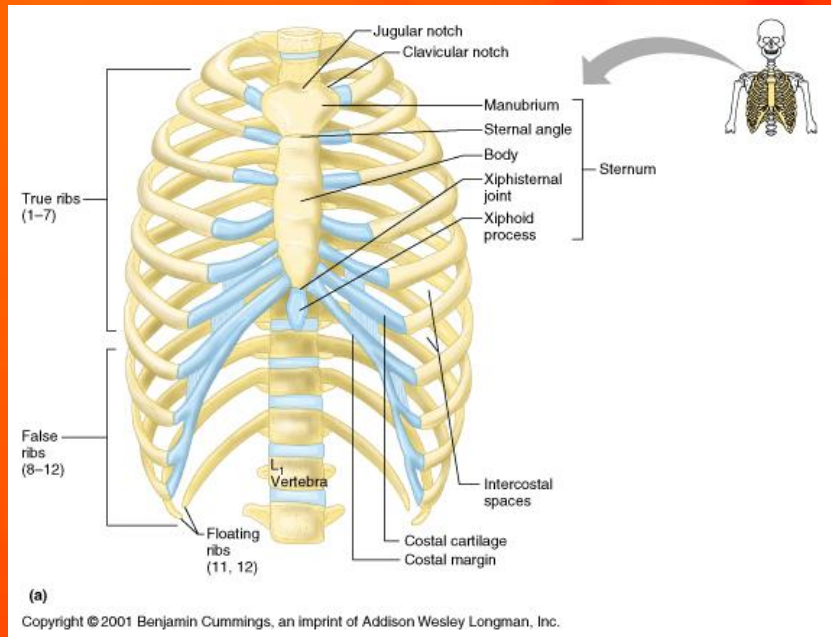

# Sternum

- *Manubrium*
- *Body of Sternum*
- *Xiphoid Process*



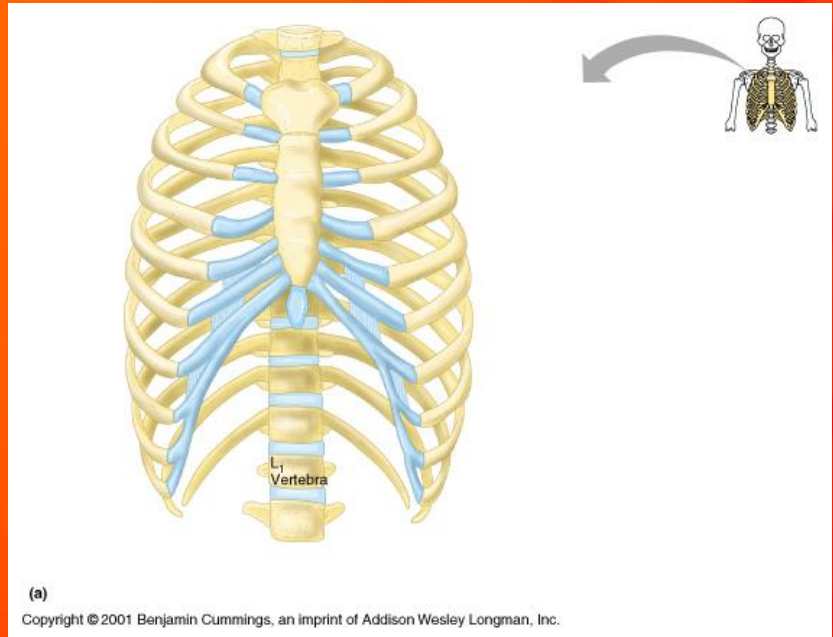

# Sacrum



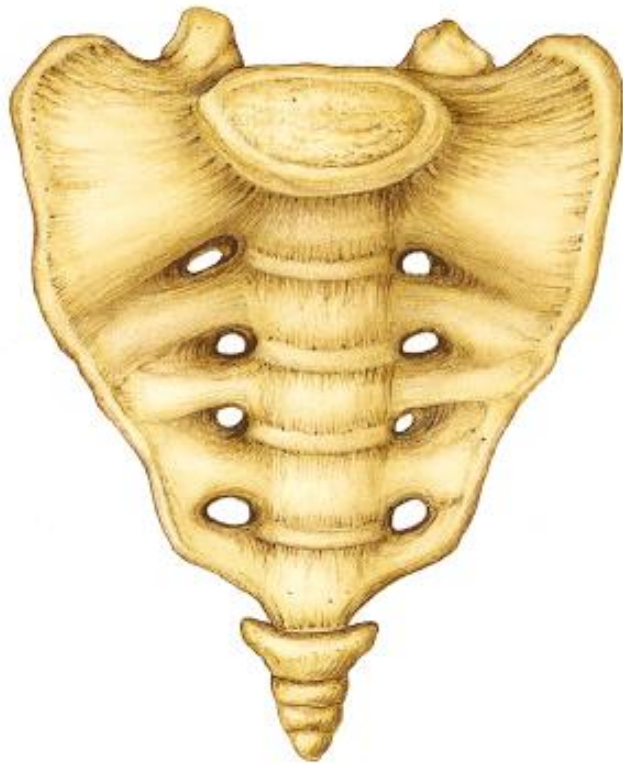

**(a) Superoanterior view**

Copyright © 2001 Benjamin Cummings, an imprint of Addison Wesley Longman, Inc.

# Coccyx