

Leg Bones

Pelvic Girdle (Hip/Coxal bones)



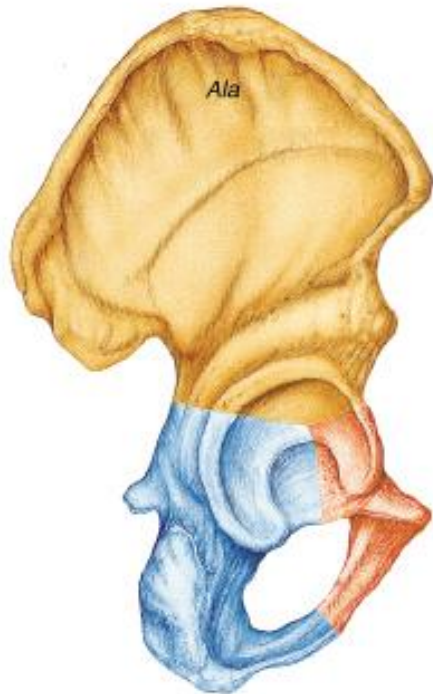

(b)

Copyright © 2001 Benjamin Cummings, an imprint of Addison Wesley Longman, Inc.

- Ilium (tan)
- Ischium (blue)
- Pubis (red)
- Obturator Foramen

• Pelvis

Symphysis Pubis

Acetabulum



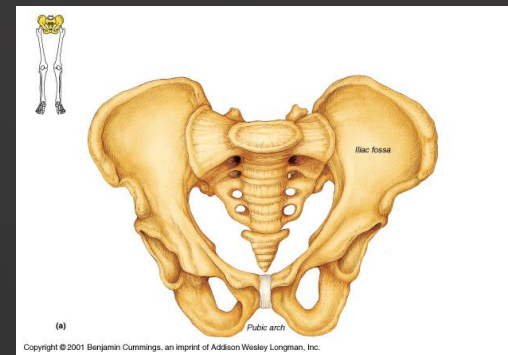

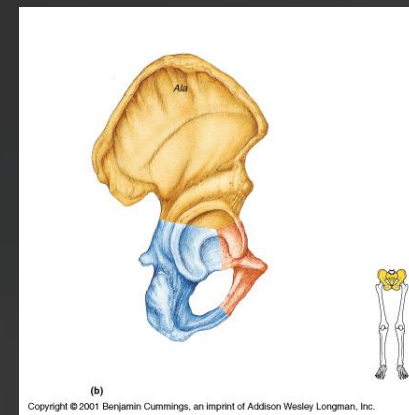

Sacrum

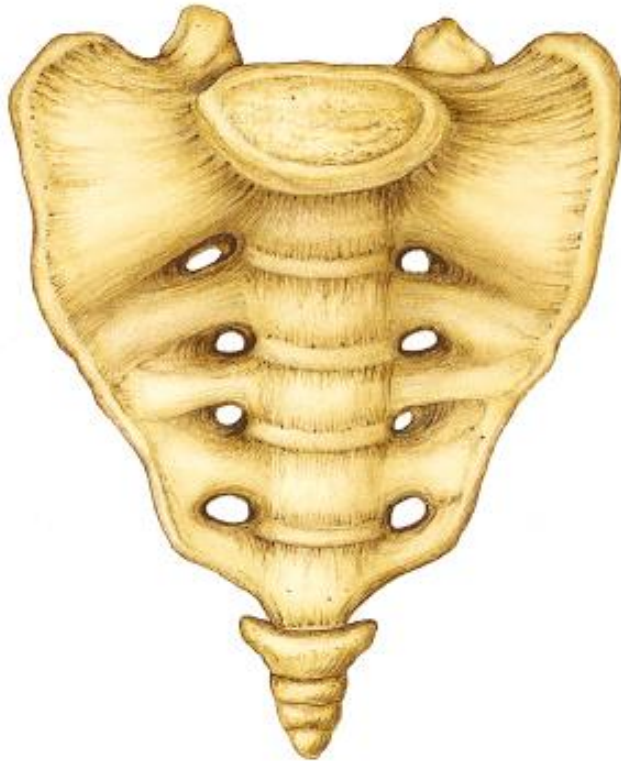

(a) Superoanterior view

Copyright © 2001 Benjamin Cummings, an imprint of Addison Wesley Longman, Inc.

- Coccyx

Femur



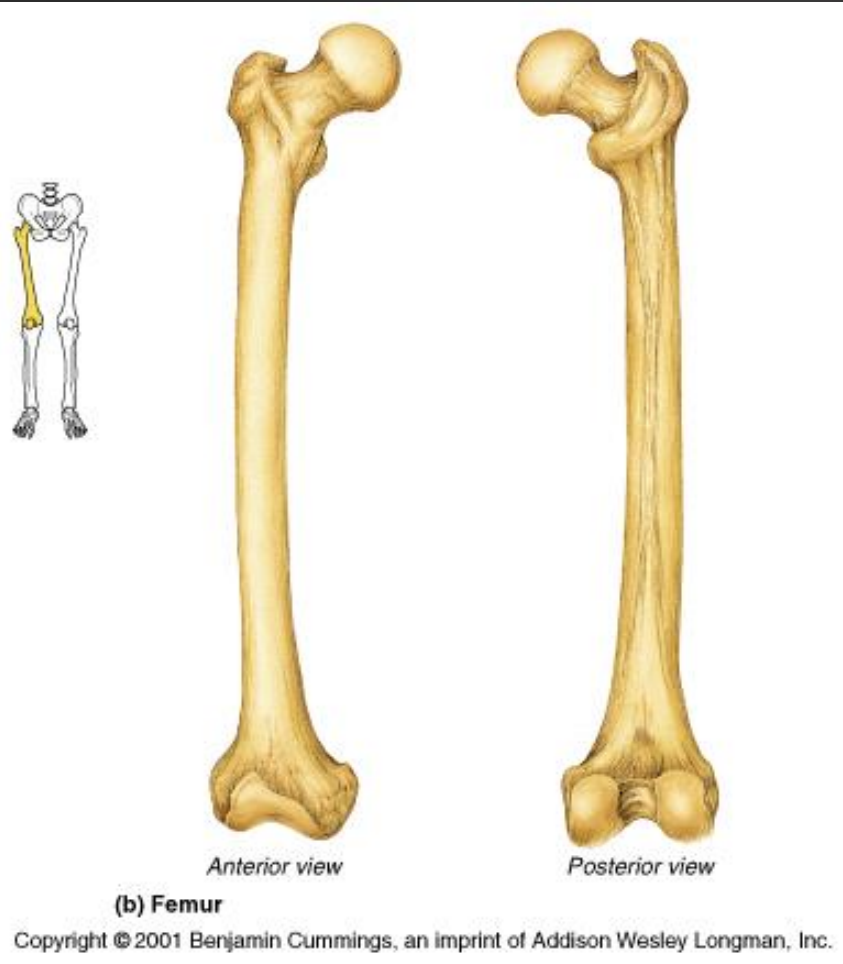

- Head of Femur
- Neck of Femur
- Greater Trochanter

Patella



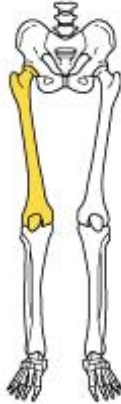

Anterior

Posterior

(a) Patella

Copyright © 2001 Benjamin Cummings, an imprint of Addison Wesley Longman, Inc.

Tibia

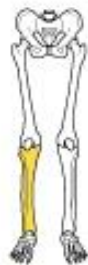

(a) Anterior view

Copyright © 2001 Benjamin Cummings, an imprint of Addison Wesley Longman, Inc.

- Medial Malleolus

Fibula



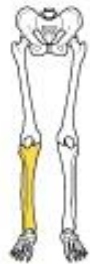

(a) Anterior view

Copyright © 2001 Benjamin Cummings, an imprint of Addison Wesley Longman, Inc.

- Lateral Malleolus

Foot Bones



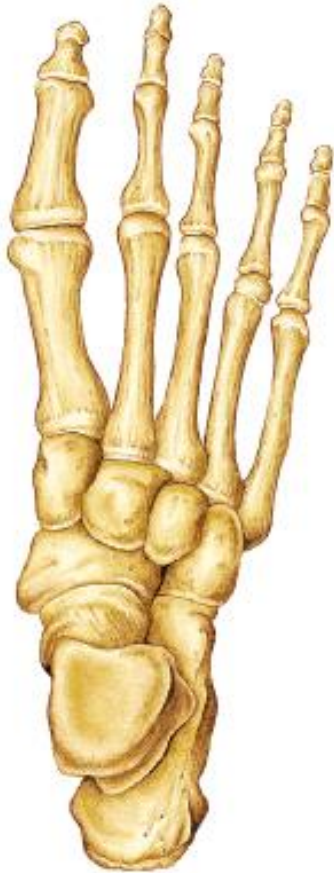

(a) Superior view

Copyright © 2001 Benjamin Cummings, an imprint of Addison Wesley Longman, Inc.

- Phalanges
- Metatarsals
- Tarsals