The skull bones



Cranium

- The cranial bones holds/protect the brain





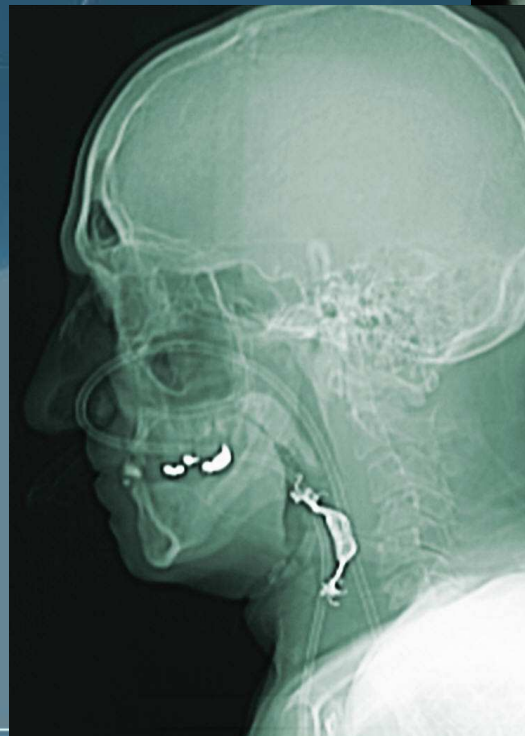

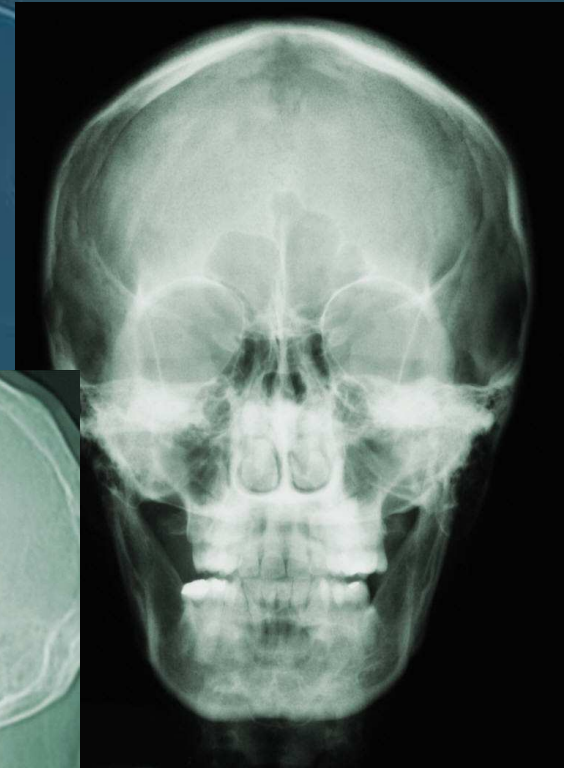

Frontal Bone

- Shell shaped, anterior (yellow)



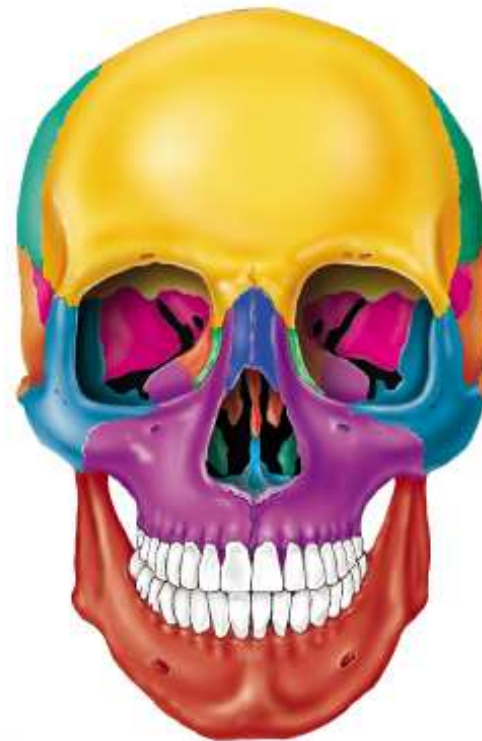

(a)

Copyright © 2001 Benjamin Cummings, an imprint of Addison Wesley Longman, Inc.



Parietal Bone

- Sides and roof of cranium (green)



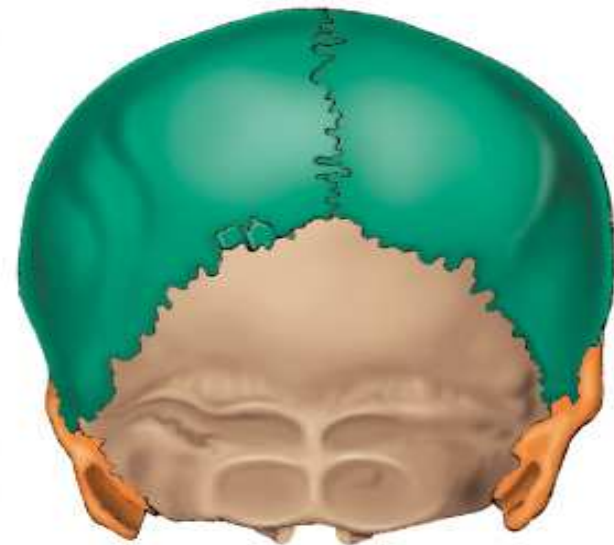

(b)

Copyright © 2001 Benjamin Cummings, an imprint of Addison Wesley Longman, Inc.



Occipital Bone

- Back and base of Cranium (tan)



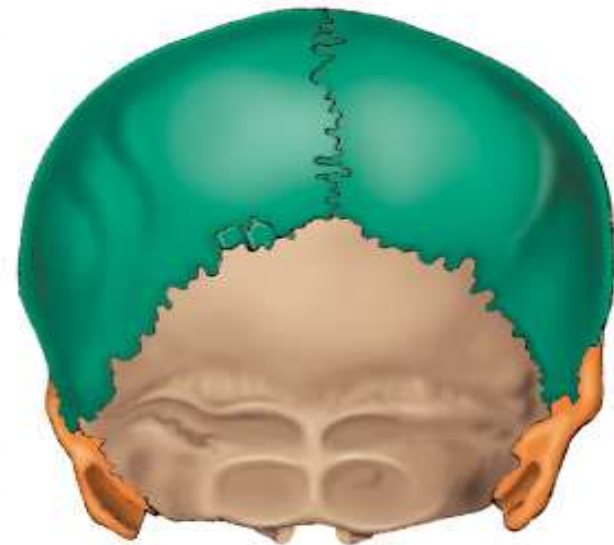

(b)

Copyright © 2001 Benjamin Cummings, an imprint of Addison Wesley Longman, Inc.



Foramen Magnum

- Large Opening (part of the occipital bone)

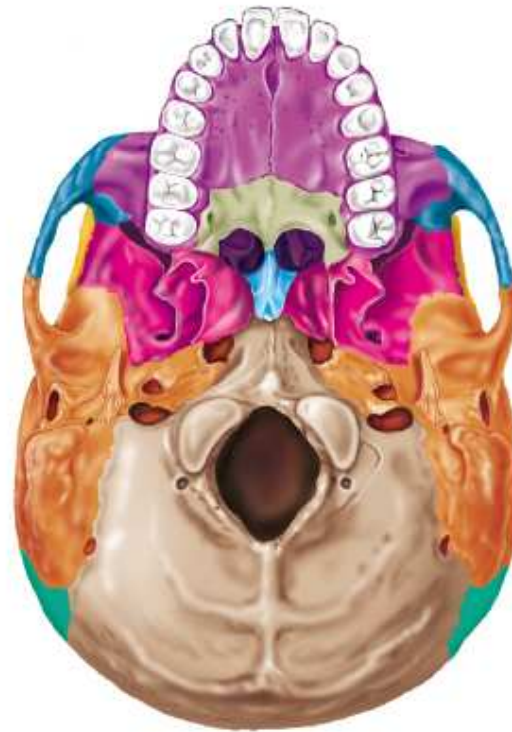

(a)

Copyright © 2001 Benjamin Cummings, an imprint of Addison Wesley Longman, Inc.

Sutures

- Juncture lines



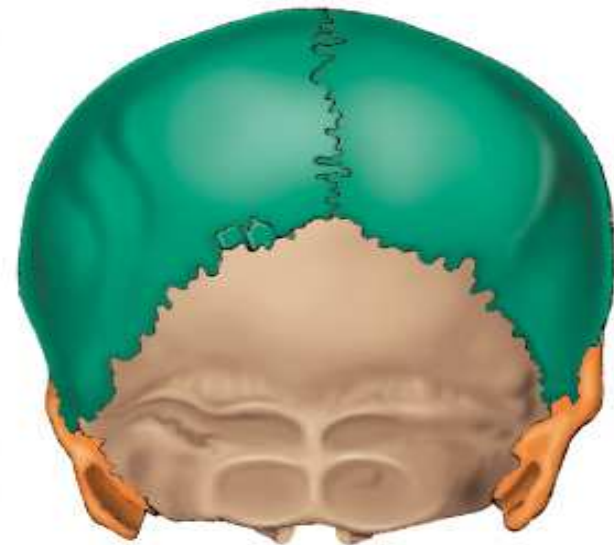

(b)

Copyright © 2001 Benjamin Cummings, an imprint of Addison Wesley Longman, Inc.





Temporal Bone

- Sides and base of cranium (orange)



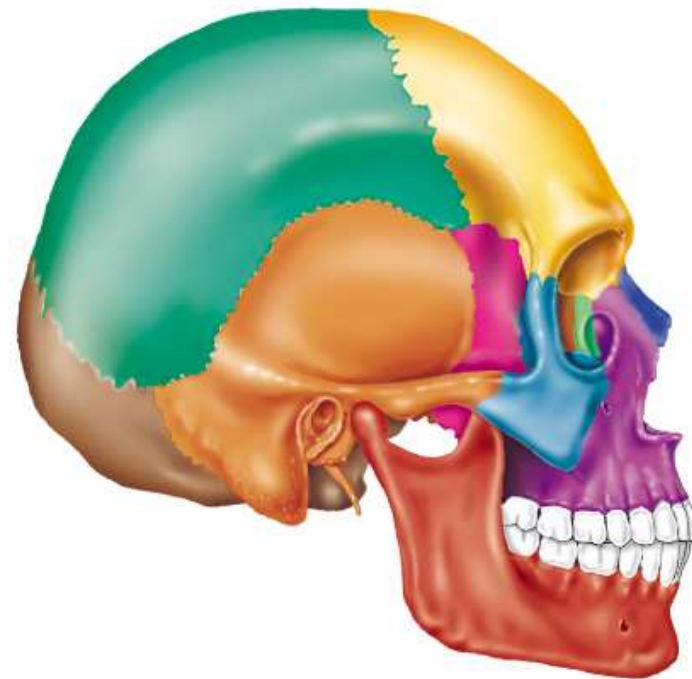

(a)

Copyright © 2001 Benjamin Cummings, an imprint of Addison Wesley Longman, Inc.





Mastoid Process

- Rounded part of temporal bone behind ear



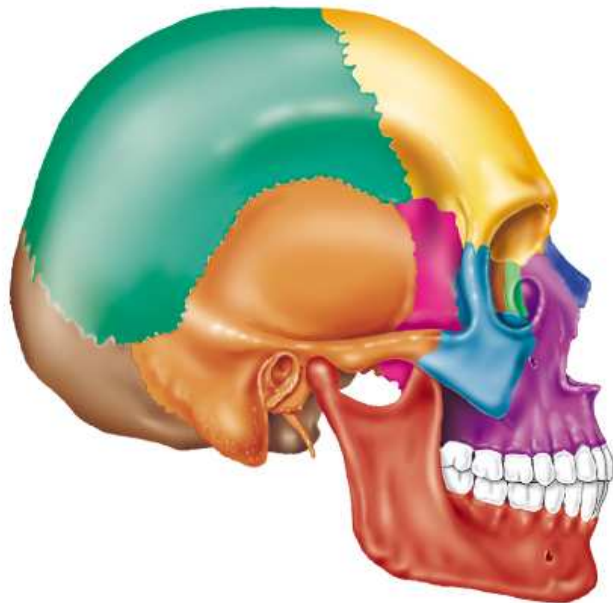

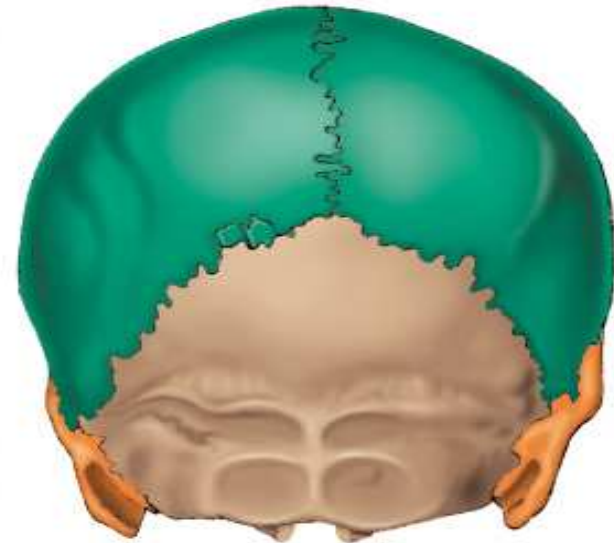

(a)

Copyright © 2001 Benjamin Cummings, an imprint of Addison Wesley Longman, Inc.

Benjamin Cummings, an imprint of Addison Wesley Longman, Inc.





Styloid Process

- Long slender, attached to temporal bone



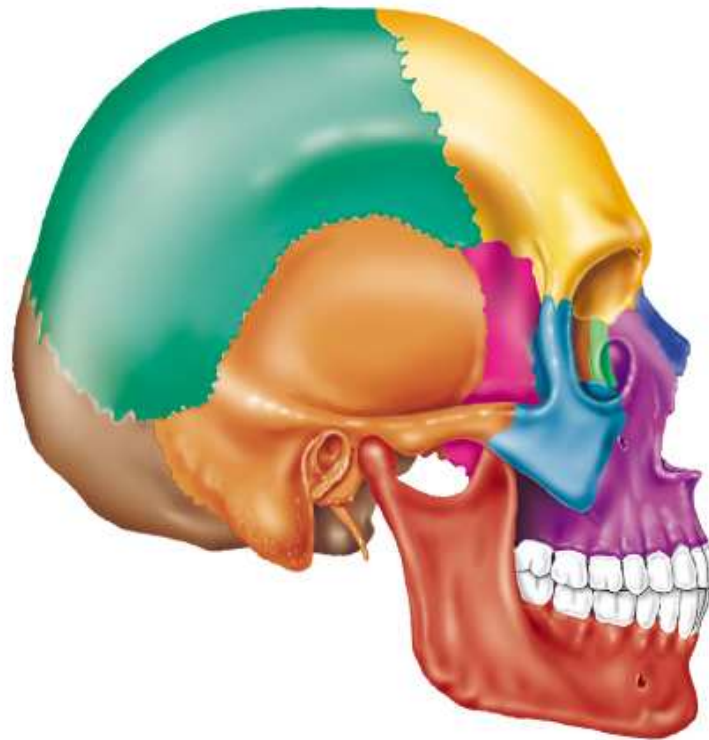

(a)

Copyright © 2001 Benjamin Cummings, an imprint of Addison Wesley Longman, Inc.



External Auditory Meatus

- Opening to ear canal



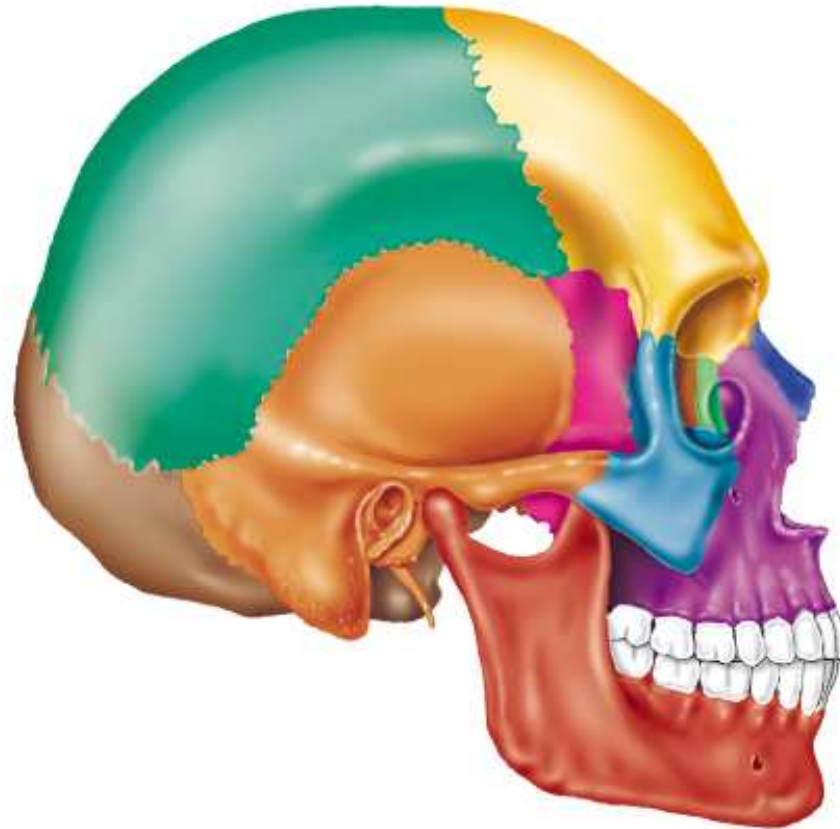

(a)

Copyright © 2001 Benjamin Cummings, an imprint of Addison Wesley Longman, Inc.





Sphenoid Bone

- Wedge shaped (bright pink)



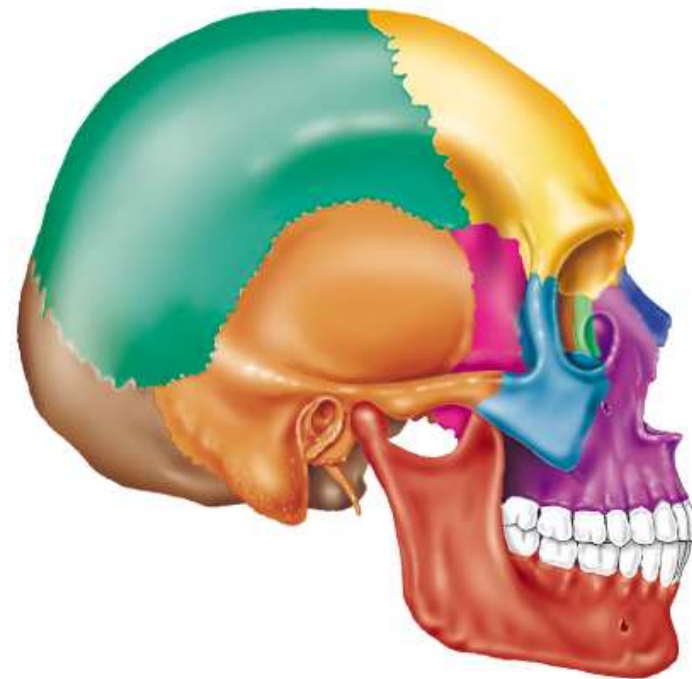

(a)

Copyright © 2001 Benjamin Cummings, an imprint of Addison Wesley Longman, Inc.





Facial Bones

- Give your face it's shape/character



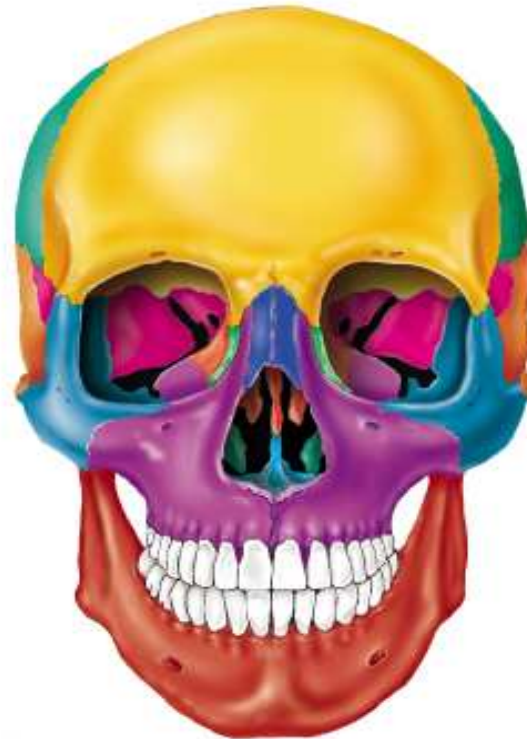

(a)

Copyright © 2001 Benjamin Cummings, an imprint of Addison Wesley Longman, Inc.





Zygomatic Bone

- Cheek bone (bright blue)



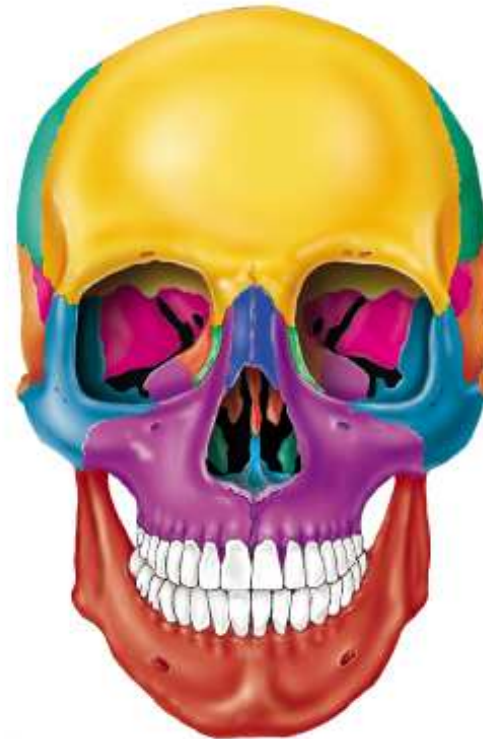

(a)

Copyright © 2001 Benjamin Cummings, an imprint of Addison Wesley Longman, Inc.





Zygomatic Arch

- Extends back from zygomatic bone (is actually a part of the temporal bone)



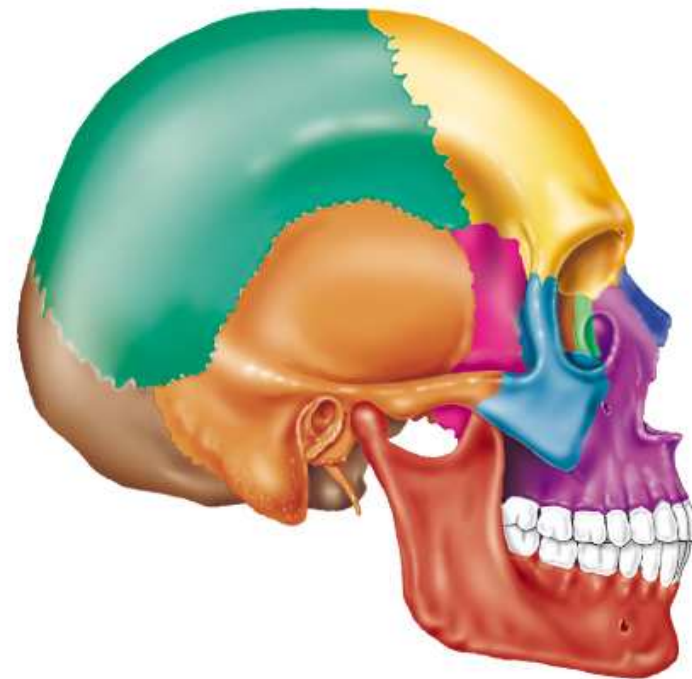

(a)

Copyright © 2001 Benjamin Cummings, an imprint of Addison Wesley Longman, Inc.





Nasal Bone

- Bridge of nose (dark blue)





(a)

Copyright © 2001 Benjamin Cummings, an imprint of Addison Wesley Longman, Inc.

Maxilla

- Upper jaw (purple)



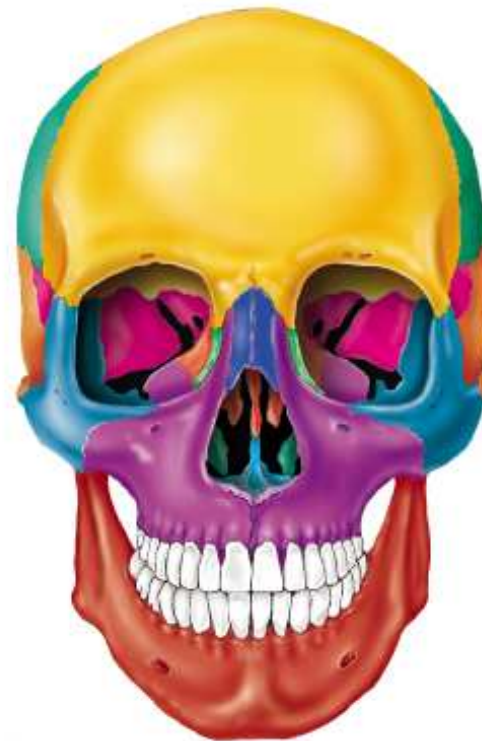

(a)

Copyright © 2001 Benjamin Cummings, an imprint of Addison Wesley Longman, Inc.





Mandible

- Lower jaw (red)



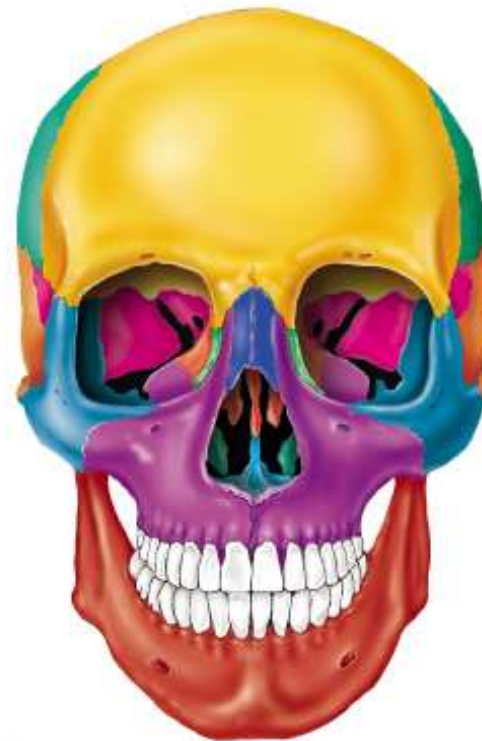

(a)

Copyright © 2001 Benjamin Cummings, an imprint of Addison Wesley Longman, Inc.





Mental Foramen

- Passage way for blood vessels



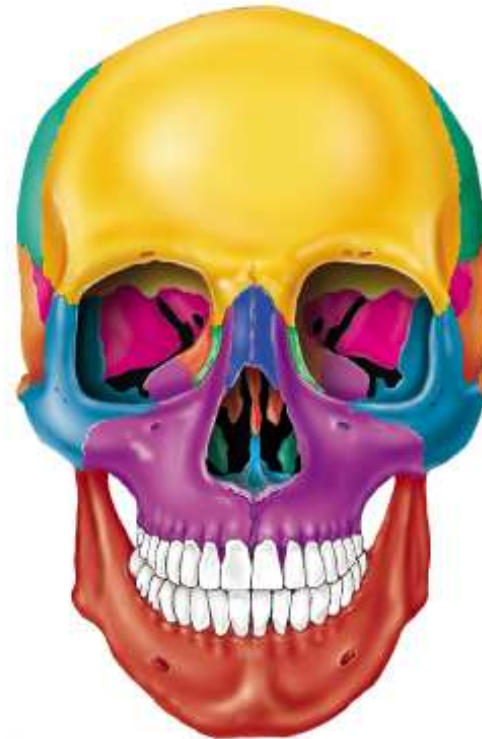

(a)

Copyright © 2001 Benjamin Cummings, an imprint of Addison Wesley Longman, Inc.

Orbit

The eye socket is made up of several bones



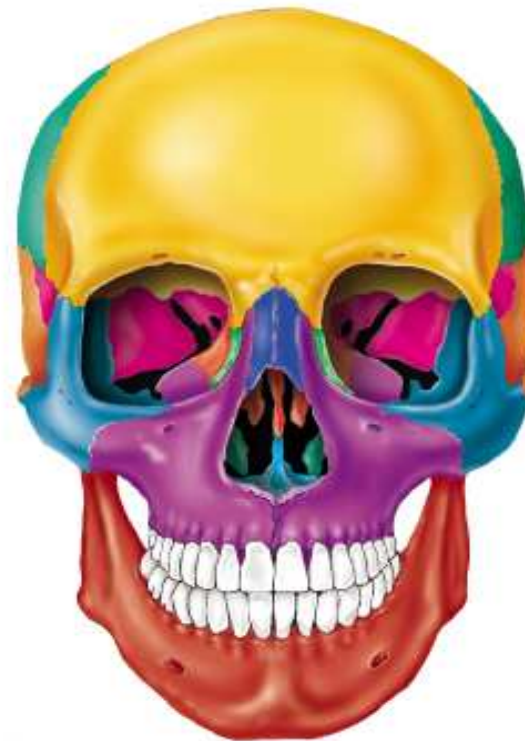

(a)

Copyright © 2001 Benjamin Cummings, an imprint of Addison Wesley Longman, Inc.

Teeth

